

Asian Research Journal of Agriculture

Volume 17, Issue 2, Page 28-35, 2024; Article no.ARJA.113411 ISSN: 2456-561X

# Clinical, Pathological and Epidemiological Aspects of Cephalopina titillator Larval, Exciter in Camelus dromedaris from the Rafsanjan Region, Iran

Hamidreza Azizi <sup>a++</sup>, Gholamali Kojouri <sup>b#\*</sup>, Yaser Pirali <sup>a#</sup>, Mahmood Maghami <sup>c†</sup> and Mohammadreza Bafti Zahirabadi <sup>c†</sup>

<sup>a</sup> Department of Pathobiology, Faculty of Veterinary Medicine, Shahrekord University, Shahrekord, Iran.

<sup>b</sup> Department of Clinical Sciences, Faculty of Veterinary Medicine, Central Laboratory, Shahrekord University, Shahrekord, Iran. <sup>c</sup> Faculty of Veterinary Medicine, Shahrekord University, Shahrekord, Iran.

. ° Faculty of Veterinary Medicine, Shahrekord University, Shahrekord, Iran.

## Authors' contributions

This work was carried out in collaboration among all authors. All authors read and approved the final manuscript.

#### Article Information

DOI: 10.9734/ARJA/2024/v17i2415

#### **Open Peer Review History:**

This journal follows the Advanced Open Peer Review policy. Identity of the Reviewers, Editor(s) and additional Reviewers, peer review comments, different versions of the manuscript, comments of the editors, etc are available here: https://www.sdiarticle5.com/review-history/113411

> Received: 18/12/2023 Accepted: 22/02/2024 Published: 02/03/2024

**Original Research Article** 

++ Associate Professor;

Asian Res. J. Agric., vol. 17, no. 2, pp. 28-35, 2024

<sup>#</sup> Professor;

<sup>&</sup>lt;sup>†</sup> Graduated student of Master Parasitology;

<sup>\*</sup>Corresponding author: E-mail: drgholam\_alikojouri@yahoo.com, kojouri@sku.ac.ir;

# ABSTRACT

The camel nasal bot fly is an obligate parasite which its larvae causes nasopharyngeal myiasis and the 3rd generation of larvae may cause serious nasal mucosal damage. The present study was conducted on Camelus dromedaris to determine the clinical assessment, seasonal prevalence and also pathological adverse effect of Cephalopina titillator in Rafsanjan region (South east of Iran). Due to history and dental formula, camels were divided into four age groups: less than two years (62 cases), two to five years (86 cases), five to nine (42 cases) and more than nine years (10 cases), which positive cases confirmed in 12 (19.4%%), 31 (36%), 40 (95.2%) and 10 (100%) cases, respectively. The major clinical signs of naturally infected camel was categorized in three main parts; Respiratory signs, nervous behavior and general symptoms which the main ones were related to stridor and nasal discharge. Suspected larvae with average 14.83±4.35 was recovered from 93 infested camels and evaluated microscopically for determining the larval stage. Furthermore, the gross and histopathological findings were recorded by using tissue samples. These non sex related findings showed that with increasing the age, susceptibility to this specific parasite infestation increased as well (p<0.001). No significant seasonal changes were recorded, but the incidence rate was higher in March, April and September. Different larval stage were mostly found in nasal cavity, nasopharyngeal and laryngeal areas which was accompanied by local inflammation, regional edema and serosanguinous exudate. Microscopical findings were showed the epithelial damage along with lymphoid hyperplasia, accumulation of inflammatory cells and remnants of necrotic tissue. However, fibroblasts proliferation, connective tissue formation along with some degrees of atrophy and focal calcification were the significant findings of chronic infestation.

These findings indicate the presence of heavy larval infestation in camel of Rafsanjan region which imposes severe economic losses and affect their health, growth and related productions. Therefore, it is recommended to carry out the necessary measures for the biological control of the camel nasal bot fly.

Keywords: Iran; Camel; Rafsanjan; fly; Cephalopina titillator larva; epidemiological aspects; chronic infestation.

## 1. INTRODUCTION

Myiasis is the infestation of the host organs or tissues by the larval stages of flies. The camel nasal bot fly is an obligate parasite which its larvae (Cephalopina titillator) causes nasopharyngeal myiasis [1] in Camelidae. It was also described an obligate camel parasite for the first time which currently belongs to the Oestridae family [2,3]. Adult female flies lay eggs on head and around the nostrils of camel from June to September. Larvae hatch spontaneously from eggs in less than a week and migrate to the nasal cavity and sinuses and then be a second stage larvae after 8 to 9 months depending on condition. suitable the temperature and competition with other larvae. Presence of C. titillator larvae adversely affects camel breathing and cause some degrees of stridor, damaging epithelial tissue and decrease milk or meat production and death [4]. Nearly eleven months after camel infestation, the third stage larvae are formed and are thrown out with sneezing. In suitable condition larvae pupate in soil and

emerge into flies [5,6,3]. It is well known that camel play a critical role in human's and animal's life in Middle East countries. The roles of camel in milk, wool and meat production and transmission of some infections to human, domestic and wild animals are important as well. Badawy and Elmadawy [7] stated that the ventral portion of the ventral nasal conchae is a main place of larval migration which causes chronic rhinitis. They have also explained that during migration and due to the large size of the 3rd generation of larvae (33-35 mm), the nasal spread of mucosal damage is serious and because of that the mortality rate increases.

Two mainly factors influence the occurrence of myiasis; those controlling the number of flies and those determining the susceptibility of the host [8]. The proliferation of flies is seasonal and mainly occur in summer, but the reason for host susceptibility is not well known. Therefore, epidemiological, clinical and pathological studies may help us to find these factors.

#### 2. MATERIALS AND METHODS

#### 2.1 Geographical Location

The present research was conducted on 384 slaughtered camel during one and a half year sampling in Rafsanjan region (Fig. 1).

Rafsanjan is located in south part of the Lut desert, in north-west of Kerman province. The city is located at 56 degrees east longitude and 30 degrees south latitude. Rafsanjan is a semiarid region in central Iran, which has a long, hot summers and sufficient chill in winters. Rafsanjan is located at an elevation of 1760.0 meters above sea level. The district's yearly temperature is 16.55 °C and it is -1.88% lower than Iran's averages. Rafsanjan typically receives about 24.01 millimeters (0.95 inches) of precipitation and has 47.29 rainy days (12.96% of the time) annually.

#### 2.2 Animals

During antemortem examination the presence of stridor, nasal discharge, headache, sneezing, coughing and other signs of upper respiratory tract discomforts were recorded. Totally, two hundred camel were examined and given identification number for further inspection. Based on owner's information and according to dental formula [9], the age was determined and divided into four age groups: less than two years (62 cases), two to five years (86 cases), five to nine (42 cases) and more than nine years (10 cases).

### 2.3 Sampling

Separated heads split longitudinally by band saw and nasal cavity, sinuses, turbinate bone, pharynx, larynx and upper part of trachea was inspected carefully. In affected camels, the number of *Cephalopina titillator* larvae, the site and the extension of gross lesions were recorded.

Recovered larvae was washed with 0.9 percent saline solution and embedded in 70 percent alcohol solution containing 5% glycerin to determine the larval stages (1<sup>st</sup>, 2<sup>nd</sup> and 3<sup>rd</sup> generation) using the method described by Zumpt [10]. For light microscopic examination, labelled tissue samples were fixed in buffered neutral formalin 10% solution and paraffin sections were cut at 5  $\mu$ m then stained with haematoxylin and eosin (H&E).

#### 2.4 Analytical Method

The relation between gender, age and other factors with larval infestation were statistically analyzed via using Chi-square test at the level of p<0.05.

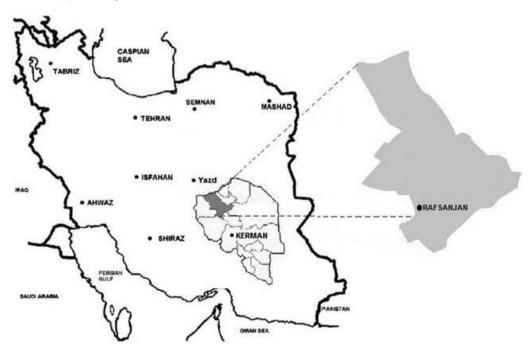

Fig. 1. The geographical location of Rafsanjan region in Kerman province, Iran

## 3. RESULTS

## 3.1 Clinical Signs

As shown in Table 1 the major clinical signs of camel bot fly larval infestation was categorized in three main parts; Respiratory signs, nervous behavior and general symptoms. Clinical signs of respiratory system involvement included mucoid to mucopurulent and sometimes blood-tinged nasal discharge (epistaxis), sneezing, coughing and inspiratory stridor, which the relative frequency of severe sneezing and mucoid discharge were higher than that other signs. Nervous behavior was consisted of nasal rubbing (19%) and forced head shaking (12%) which may a part of restlessness due to the presence of an occupying lesion in nasopharynx or sinuses. The other signs were not specific and relate to secondary bacterial infection (fever, lymph node enlargement and increase heart rate) and chronic illness (weight loss and inappetence).

## 3.2 Larval Collection and Identification

Out of the 200 inspected camels, larval infestation were positively recorded in 93 cases, which shows a significant prevalence, equivalent to 48.5% in Rafsanjan region. The average number of isolated larvae was equal to  $14.83 \pm 4.35$ , and the nonsignificant highest number belonged to female camels (Fig. 2).

Table 1. Major clinical signs of nasal camel bot fly larval (Cephalopina titillator) infestation in
Rafsanjan region

	Clinical signs	Description	Frequency (Relative frequency)
Respiratory	Stridor	Sneezing	63 (64.94%)
signs		Coughing	22 (22.68%)
-		Grooming	42 (43.29%)
		Snoring	33 (34.02%)
	Nasal discharge	Epistaxis	15 (15.46%)
		Sticky mucus discharge	60 (61.85%)
	Dyspnea	Difficulty in inspiration	14 (14.43%)
Nervous	Restlessness	Head shaking	12 (12.37%)
behavior		Rubbing nose	19 (19.58%)
General sympt	toms	Inappetence	29 (29.89%)
		Weight loss	25 (25.77%)
		Fever	10 (10.3%)
		Lymph node enlargement	5 (5.15%)
		Increase heart rate	25 (25.77%)

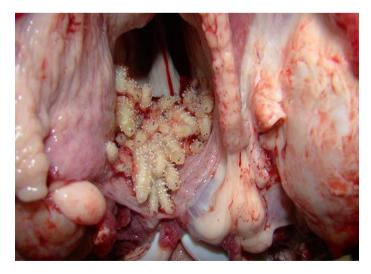

Fig. 2. Post mortem view of heavy infestation with *Cephalopina titillator* larvae in pharyngeal region

Different larval stage were mostly found in nasal cavity, nasopharyngeal and laryngeal areas which was accompanied by local inflammation, regional edema and serosanguinous exudate (Fig. 3).



#### Fig. 3. Ventral view of a third-stage larvae with sharp black mouth hooks recovered from a camel

The relation between clinical symptoms and the larval generation stage were also considered and our results showed that with increasing in number of 2<sup>nd</sup> and 3<sup>rd</sup> larval infestation, occurrence of forced inspiration as well. As shown in Fig. 2, a significant part of the nasopharyngeal space is occupied by *Cephalopina titillator* larvae, which leading to dyspnea and coughing.

As shown in Table 2 and due to history and dental formula, positive cases confirmed in 12 (19.4%%), 31 (36%), 40 (95.2%) and 10 (100%) cases. These non sex related findings showed that with increasing the age, susceptibility to this specific parasite infestation increased as well (p<0.001). No significant seasonal changes were recorded, but the incidence rate was higher in March, May and September.

# **3.3 Histopathological Findings**

Larval infestation was mostly observed in nasal cavity and nasopharyngeal region with limited extension to the sinuses. The alive *C. titillator* larvae were firmly attached to mucosal membrane which was accompanied by irritation, serosanguinous secretion and local hemorrhage. The underlying mucosa was thicker and darker than normal condition and also inflamed. In microscopical examination some degrees of mucosal damage, hyperemia, necrotic debris, ulceration, lymphoid hyperplasia, accumulation of inflammatory cells and fibrotic tissue formation

were recorded. Focal calcification, cell atrophy and fibroblastic cell proliferation were also observed (Fig. 4).

## 4. DISCUSSION

In the present article authors try to describe the clinical manifestation of nasal bot fly myiasis for the first time. This larval infestation reduces milk production, fertility and other physiological performances and also breathing difficulties which finally accompanied by economic losses. Numerous researchers were called Cephalopina titillator larval infestation as a common camel obligate parasite, but none of them never categorized its specific clinical signs. Three major symptoms were recorded in infected camels which mainly related to respiratory distress (nasal discharge, sneezing, coughing and inspiratory stridor), nervous signalments (nasal rubbing and forced head shaking) and general discomforts (fever, enlargement of lymph nodes, increase heart rate, weight loss and inappetence). Serous nasal discharge generally indicates disease conditions affecting the nasal passages or upper respiratory tract. Furthermore, inflammatory conditions involvina the nasopharyngeal region, increased production of glandular secretions which initially are serous but later become mucoid and purulent as secondary bacterial invasion induces an influx of neutrophils [11]. In these cases the main causes of epistaxis and sanguineous nasal discharge were trauma and erosive or invasive conditions which induced by larval accumulation and irritation. Head shaking along with coughing and sneezing directly relate to the presence of occupying lesion in nasopharyngeal cavity, however anesthesia and blocking the trigeminal or caudal nasal nerve have been resolved the involuntary types of head shaking in horse [12,13].

The overall infestation rate was estimated equal to 46.5% among 200 inspected camel which very close to Al-Ani and Amr [14] study and lower than others [3]; Oryan et al., [5] (58.1%); [15] (52%)]. These variations between nasal bot fly larval prevalence might be due to the number of samples, season and location of sampling. Rafsanjan is a semiarid region in the center of Iran, which provides suitable conditions for seasonal nasal botfly proliferation, as previously has described by Yao et al [3]. Many investigators revealed that the larval infestation was affected by geographical condition, age, sex and season [5]. Our obtained results

Age (Years)	Frequency	Larval infestation	
		Positive	Negative
<2	42 (21%)	12ª(19.4%)	50 <sup>a</sup> (80.6%)
2 - 5	96 (48%)	31 <sup>a</sup> (36%)	55 a(64%)
5 - 9	52 (26%)	40 <sup>b</sup> (95.2%)	2 <sup>b</sup> (4.8%)
9<	10 (5%)	10 <sup>a</sup> (100%)	0
Total	200 (	93(46.5%)	107(53.5%)
<i>P</i> value	NS	<0`001	· · · ·

 Table 2. Age related nasal camel bot fly larval (Cephalopina titillator) infestation in

 Rafsanjan region

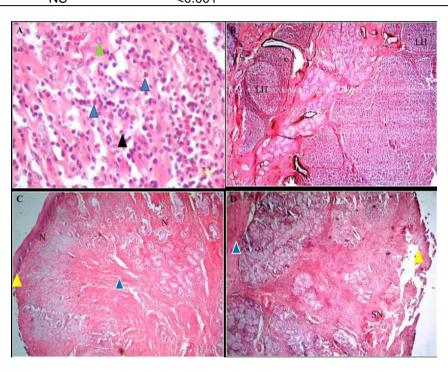

Fig. 4. Histopathological findings; A: Submucosal aggregation of mononuclear cells dominantly lymphocytes (black arrow head), plasma cells (green arrow head) eosinophils (blue arrow head), B: Lymphoid hyperplasia (LH), C: Ulcerative damage (yellow arrow head) and scratching of the mucous surface associated with some degrees of necrosis (N) and scar formation (blue arrow head), D: Ulcerative damage (yellow arrow head), the destroyed mucosal gland and replaced by fibrotic tissue formation (blue arrow head) and sever necrosis (SN)

revealed that the prevalence of larval infestation was not sex related (P>0.05) but increase with the age. Higher prevalence of nasal botfly larva was significantly recorded in camel aged 5-7 years in compare with younger ones (P<0.001). Also, The considerable prevalence rate was observed in camel aged over 9 years which was equal to 90%. These results are closed to Yao et al [3], Shakerian et al [16] and Fatani & Hilali [15] findings. No significant seasonal changes were recorded either, but the incidence rate was higher in March (63.3%), April (51.6%) and September (51.6%) which inconsistent with previous study [14]. These authors have stated that the prevalence of larval infestation increased in cold season, because of changes of management and feeding.

The invasion of larvae and their attachment to the mucous membrane leads to hyperemia, edema, erosion, hemorrhage, necrosis and immune response, which system causes lymphoid proliferation and aggregation of inflammatory cells. These observations are somewhat consistent with the findings of Yao et Lymphoid hyperplasia is the rapid al [3]. proliferation of lymphocytic cells that resemble lymph tissue which may occur with bacterial, viral and parasitic infections. In response to physical erosion and epithelial tissue traumas, connective and fibrotic tissue formation will be expected which were showed in figure 4. Fibroblasts proliferation, connective tissue formation along with some degrees of atrophy and focal calcification were also the significant findings of chronic infestation.

## 5. CONCLUSION

Our findings indicate the presence of heavy larval infestation in camel of Rafsanjan region which imposes severe economic losses and affect their health, growth and related productions. Therefore, it is recommended to carry out the necessary measures for the biological control of the camel nasal bot fly.

# CONSENT

It is not applicable.

# ETHICS APPROVAL

The experimental procedures carried out in this study complied with the guidelines of Shahrekord University (Shahrekord, Iran) for the care and use of animals.

# ACKNOWLEDGEMENT

The authors would like to thank the directorate of postgraduate studies, Dr. Sadegh Shirian Shalamzari and Central Laboratory of Shahrekord University for their financial, professional and laboratory supports.

## **COMPETING INTERESTS**

Authors have declared that no competing interests exist.

# REFERENCES

- 1. Wall RL, Shearer D. Veterinary ectoparasites: Biology, pathology and control. John Wiley & Sons; 2008.
- Hussein MF, Elamin FM, El-Taib NT, Basmaeil SM. The pathology of nasopharyngeal myiasis in Saudi Arabian camels (*Camelus dromedarius*). Veterinary Parasitology. 1982;9(3-4):179-183.
- Yao H, Liu M, Ma W, Yue H, Su Z, Song R, Yang J. Prevalence and pathology of *Cephalopina titillator* infestation in *Camelus bactrianus* from Xinjiang,

China. BMC Veterinary Research. 2022;18 (1):360.

- 4. Mohammadpour R, Champour M, Tuteja F, Mostafavi E. Zoonotic implications of camel diseases in Iran. Veterinary Medicine and Science. 2020;6(3):359-381.
- Oryan A, Valinezhad A, Moraveji M. Prevalence and pathology of camel nasal myiasis in eastern areas of Iran. Trop Biomed. 2008;25(1):30-36.
- 6. El-Hawagry MS, Abdel-Dayem MS, Al Dhafer HM. The family Oestridae in Egypt and Saudi Arabia (Diptera, Oestroidea). ZooKeys. 2020;947:113.
- 7. Badawy AM, Elmadawy RS. Computed tomographic features of the Camel Nasal Myiasis. Journal of Advanced Veterinary Research. 2015;5(2):47-52.
- 8. Scott, D.W. Large animal dermatology. WB Saunders. 1988;248-250.
- 9. Al-Ani FK. Camel management and diseases. 1st ed. Amman, Jordan: Al-Sharq Printing Press. 2019;263-268.
- Zumpt F. Myiasis in man and animals in the Old World. A textbook for physicians, veterinarians and zoologists. Butterworth's, London, UK; 1965.
- 11. Smith BP, David C, Metre V, Pusterla N. Large Animal Internal Medicine. St. Louis, Missouri, Elsevier Mosby. 2020;1030.
- 12. Roberts VLH, McKane SA., Williams A, Knottenbelt DC. Caudal compression of the infraorbital nerve: a novel surgical technique for treatment of idiopathic headshaking and assessment of its efficacy in 24 horses. Equine Veterinary Journal. 2009;41(2):165-170.
- Aleman M, Williams DC, Brosnan RJ, Nieto JE, Pickles KJ, Berger J, Madigan JE. Sensory nerve conduction and somatosensory evoked potentials of the trigeminal nerve in horses with idiopathic headshaking. Journal of Veterinary Internal Medicine. 2013;27(6):1571-1580.
- Al-Ani F, Amr Z. Seasonal prevalence of the larvae of the nasal fly (*Cephalopina titillator*) in Camels in Jordan. Revue d'élevage et de Médecine Vétérinaire Des Pays Tropicaux. 2016; 69(3):125-7.
- Fatani A, Hilali M. Prevalence and monthly variations of the second and third instars of *Cephalopina titillator* (Diptera: Oestridae) infesting camels (Camelus dromedarius) in the Eastern Province of Saudi Arabia. Veterinary Parasitology. 1994;1;53(1-2):14 5-51.

### 16. Shakerian A, Hosseini SR, Abbasi M. Prevalence of Cephalopina titillator (Diptera: Oestridae) larvae in one-humped

camel (*Camelus dromedarius*) in Najaf-Abad. Iran Global Veterinaria. 2011; 6(3):320–3.

© Copyright (2024): Author(s). The licensee is the journal publisher. This is an Open Access article distributed under the terms of the Creative Commons Attribution License (http://creativecommons.org/licenses/by/4.0), which permits unrestricted use, distribution, and reproduction in any medium, provided the original work is properly cited.

Peer-review history: The peer review history for this paper can be accessed here: https://www.sdiarticle5.com/review-history/113411