Asian Journal of Medical Principles and Clinical Practice

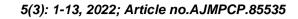

Effect of Calcium Carbide Induced Ripened Fruit on the Hippocampus of Adult Wistar Rats

P. C. Ibeachu^{a*} and I. L. Nwidobie^a

^a Department of Human Anatomy, Faculty of Basic Medical Sciences, College of Health Sciences, University of Port-Harcourt, Rivers State, Nigeria.

Authors' contributions

This work was carried out in collaboration between both authors. Both authors read and approved the final manuscript.

Article Information

Open Peer Review History:

This journal follows the Advanced Open Peer Review policy. Identity of the Reviewers, Editor(s) and additional Reviewers, peer review comments, different versions of the manuscript, comments of the editors, etc are available here: https://www.sdiarticle5.com/review-history/85535

Original Research Article

Received 21 January 2022 Accepted 29 March 2022 Published 30 March 2022

ABSTRACT

Introduction: Calcium carbide (CaC_2) produces acetylene gas that quickens the ripening process of fruits because it has similar properties to ethylene. CaC_2 as a toxic substance has deleterious effects on several organs, especially on the nervous system.

Method: This study was carried out to investigate the neurotoxicity effect of CaC_2 on the hippocampus. Twenty-eight male Wistar rats were grouped into 4 groups of 7 animals. Group1 (control) received distilled water while Group2, Group3 and Group4 were administered with 100mg/kg CaC₂ in water for 7, 14 and 21 days respectively. The rats in each group were subjected to the Barnes Maze test and observations were recorded. On completion of the tests which lasted for 2 days, the rats were sacrificed, and their brains were extracted and processed for neuropathological examination. The results of the Barnes Maize test showed a significant difference with control on the 7th, 14th and 21st days CaC₂ administered rats (P<0.05).

Results: Neuropathological examination revealed extensive neuronal degeneration and vacuolation of the pyramidal layer, molecular layer and granular layer of the hippocampus in the calcium carbide group which worsen at the third week. The Natural banana group showed rapid duration dependent proliferation of the Neuronal cells with a well-preserved Neuronal architecture. This may suggest that Natural ripened Banana is composed of some mitotic compositions. The calcium carbide and vitamin C group had a better neuronal architecture which was evident at third week. This also showed that Vitamin C has an ameliorative effect in calcium carbide poison.



^{*}Corresponding author: E-mail: chinagorom.ibeachu@uniport.edu.ng;

Conclusion: This study has demonstrated the neurodegenerative effects of CaC₂ on the hippocampus and concurrent Neurobehavioral changes in hippocampal-related learning and memory ability.

Keywords: Wistar Rat, Calcium carbide, Hippocampus, Neuropathology, Behavioral studies.

1. INTRODUCTION

Calcium carbide (CaC₂) ripened fruits and vegetables are consumed on daily basis due to lack of awareness and ignorance [1]. CaC₂can induce ripening within 24 hours and the fact that it is cheap makes it a popular ripening agent among banana marketers. especially in developing countries [2]. The fast-ripened fruits contain harmful properties because CaC2 contains traces of arsenic and phosphorus and the production of acetylene gas has a hazardous effect on human health mainly for the nervous system [3].

Impurities like arsenic and phosphorus found in industrial grade CaC₂ cause dizziness, frequent thirst, irritation in the mouth and nose, weakness, permanent skin damage, difficulty in swallowing, vomiting, and skin ulcer among workers who are in direct contact with these chemicals while applying the ripening agent. Higher exposures may even cause undesired fluid build-up in lungs (pulmonary oedema) [4]. The brain is most vulnerable to oxidative damage compared to other organs due to its biochemical and physiological properties. It consumes an inordinate fraction (20%) of total oxygen consumption for its relatively small weight (2%) of body weight.). According to Kjuus et al. [5] and Kurtoglu et al. [6], acetylene gas released by CaC₂, is an asphyxiant and may affect the nervous system by inducing prolonged hypoxia, which causes headache, dizziness, mood disturbances, sleepiness, mental confusion, memory loss, cerebral oedema (swelling in the brain caused by excessive fluids) and seizure. The hippocampus belongs to the limbic system and plays important roles in the consolidation of information from short-term to long-term memory and spatial navigation [7]. Studies have shown that the hippocampus, which is the center for learning and memory, is highly vulnerable to neurotoxins [8]. The use of CaC_2 as a ripening agent by fruit vendors in Nigeria is still ongoing despite the health hazard. Therefore; the aim of this study was to investigate the neurodegenerative effect of CaC₂ on the hippocampus of a Wistar Rat and the resultant neurobehavioral-related changes

2. MATERIALS AND METHODS

2.1 Experimental Animal

Twenty-eight adult male Wistar albino rats weighing between 210g and 220g were used for this research. The animals were obtained and acclimatized at the animal house, Faculty of Basic Medical Sciences, University of Port Harcourt, Rivers State, Nigeria. All animals were handled in accordance with the guidelines for animal research as detailed in the NIH Guidelines for the Care and Use of Laboratory Animals [9].

2.2 Formulation of Toxicant

Samples of CaC_2 were obtained from a welding and fabrication workshop in Rumuosi/Rumekini, Obio/Akpor Local Government Area of Rivers State, Nigeria. 2g of CaC_2 was mixed in 50ml distilled water. The LD₅₀ oral of CaC_2 is >2000 mg/kg [10].



Fig. 1. Calcium carbide

2.3 Experimental Design

A total number of twenty-eight Wistar rats were grouped into 4 groups of 7 animals each. Group 1 (control) were fed with standard rat chow and water. Group 2 (naturally ripened banana) were fed with standard rat chow, water and 2ml of naturally ripened banana juice. Group 3 was given 2ml of calcium carbide ripened banana juice orally and fed with standard rat chow and water. Group 4 were given 2ml of the calcium carbide ripened banana and 200mg/kg body weight of vit C and fed with standard rat chow on daily basis.

2.4 Neurobehavioral Study

Barnes Maze test assesses cognitive deficits in rodent models of CNS disorders. It measures learning abilities without forcing the subjects to perform a task under unnatural conditions, i.e. swimming in water. Testing occurs on a circular platform with numerous escape holes ringed around the center of the platform. Bright overhead lighting creates an aversive stimulus, encouraging the animal to seek out the Target Escape Hole, which is attached to an escape tube, and escape from the light.



Fig. 2. Barnes maze test

2.5 Histological Staining

On completion of the passive avoidance test, the rats were sacrificed and perfused transcardially. The brains were extracted, post fixed overnight in 10% formal saline and then embedded in paraffin wax. Sagittal sections were prepared at 5μ m thickness and collected for histological staining with toluidine blue stain.

2.6 Method of Data Analysis

Findings were tabulated and analyzed with results expressed as mean \pm SEM. Statistical analysis was done using one-way Analysis of Variance (ANOVA). The results were compared using Post-hoc (LSD) test. Results were considered significant at p< 0.05.

3. RESULTS

3.1 Barnes Maze Task

The effect of application of different group treatment and visual memory and cognition

assessment on rat in various trials is also demonstrated in Fig. 3 Mean level of visual memory and cognition assessment in the control and test groups were 183.20 ± 71.53, 127.0 ± 25.72 and 85.60 ± 34.05 for trial 1, 2, and 3 which increased significantly. respectively, Application of Barnes maze task treatment also significantly increased visual memory and cognition assessment of rat between 26.80 ± 1.96^{*} , $11.0 \pm 2.45^{*}$ to 21.20 ± 6.61 for Natural banana group, 34.0 ± 7.35*, 200.40 ± 60.99 to 232.60 ± 19.84* for Carbide + banana group and 172.20 ± 52.17, 45.80 ± 0.49 and 73.20 ± 0.49 for Carbide+ banana+ Vit C.

The result for week two for treatment group and visual memory and cognition assessment on rat is demonstrated in Fig. 4 Mean level of visual memory and cognition assessment in the control and test groups were 14.80 ± 1.96, 133.4±68.2s. 46.40 ± 3.92 and 55.80 ± 2.94 for trial 1. 2. and 3 respectively. which increased significantly. Application of visual memory and cognition assessment treatment significantly increased between 21.20 \pm 6.61, 14.80 \pm 2.94* to 14.60 \pm 2.21* for Natural banana group, 148.20 ± 61.97*, 44.0 ± 11.02 to 300.0± 0.0* for Carbide + banana group. But showed 31.40 ± 12.49, 17.40 ± 2.21* to 58.80 ± 9.31 for Carbide+ banana+ Vit C which was statistically insignificant.

Conversely, result for week three on application of different treatment group and visual memory and cognition assessment treatment on rat is demonstrated in Fig. 5. Showed the visual memory and cognition assessment in the control group were 47.20 ± 11.20 , 54.80 ± 16.71 and 51.80 ± 4.82 for trial 1, 2, and 3 respectively, which increased significantly. Application of various Barnes maze task treatment also significantly increased visual memory and cognition assessment of rat between 17.0 ± 5.39 . 13.60 ± 2.40 to 14.0± 2.16 for Natural banana group, 216.20 ± 44.39*, 136.40 ± 30.02* to 243.40 ± 56.6* for Carbide + banana group and 204.0± 58.79*, 78.80 ± 18.86 to 41.60 ± 7.10 for Carbide+ banana+ Vit C.

We observed significant changes in the hippocampal morphology across different groups with massive duration dependent changes in the cytoarchitecture of the hippocampus.

Week 1: The control group showed the normal cytoarchitecture of the regions of the hippocampus. The of pyramidal cells inCA1, 2, 3 and 4 regions were visible and well persevered,

while dentate gyrus (DG) showed normal granular cells (Group 1, Fig. 6A&B).The group 2 which is the Natural ripened banana group showed a well preserved cytoarchitecture of the hippocampal neurons which was duration dependent (Fig. 6C&D.) The calcium carbide group showed destruction of the pyramidal cell layer of the CA1 region (necrosis), with fewer

cells observed in the molecular layer when compared with the control group. There were vacuolations and disintegration of granule cells of the DG with no obvious change in its overall cytoarchitecture (Fig. 6, E& F). The group 4(Calcium carbide and Vitamin C, showed a restored cytoarchitecture of the neurons with densely packed cells (Fig. 6, G& H).

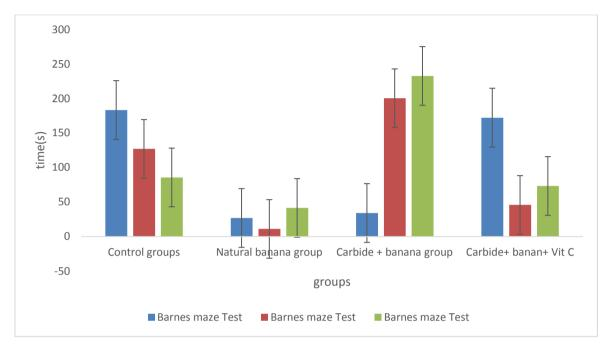

Fig. 3. Visual memory and cognition assessment in week 1 using Barnes maze Task

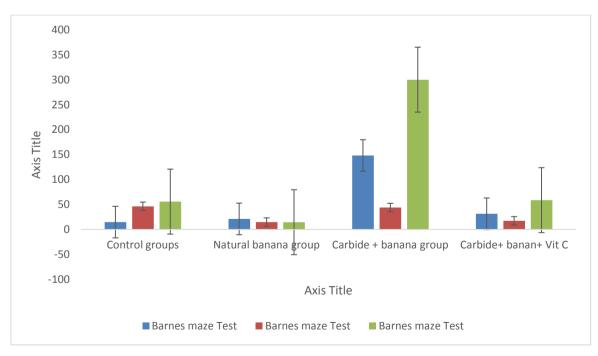

Fig. 4. Visual memory and cognition assessment in week 2 using Barnes maze Task

Group	Treatment	Barnes maze Test (Week 1)			Barnes maze Test (week 2)			Barnes maze Test (week 3)		
-		Trial 1	Trial 2	Trial 3	Trial 1	Trial 2	Trial 3	Trial 1	Trial 2	Trial 3
Group 1	Control	183.20 ±	127.0 ±	85.60 ±	14.80 ± 1.96	46.40 ± 3.92	55.80 ± 2.94	47.20 ±	54.80 ±	51.80 ± 4.82
-	groups	71.53a, b	25.72a	34.05 b	В	a, c	a, b	11.20b, c	16.71B	b
Group 2	Natural	26.80 ±	11.0 ±	41.40 ±	21.20 ± 6.61	14.80 ± 2.94* b	14.60 ± 2.2* b, c	17.0 ± 5.39	13.60 ± 2.40	14.0± 2.16
-	banana group	1.96*c	2.45*b	0.25B	В			b, c	b, c	b
Group 3	Carbide +	34.0 ± 7.35*	200.40 ±	232.60 ±	148.20 ±	44.0 ± 11.02	300.0± 0.0*	216.20 ±	136.40 ±	243.40 ± 56.6*
-	banana group	С	60.99a, c	19.84*a, c	61.97* a, c	a, c	a, c	44.39* a	30.02* a	a, c
Group 4	Carbide+	172.20 ±	45.80 ±	73.20 ±	31.40 ±	17.40 ±	58.80 ± 9.31	204.0±	78.80 ±	41.60 ± 7.10b
	banan+ Vit C	52.17a, b	0.49b	0.49 B	12.49 b	2.21* b	a, b	58.79* a	18.86 A	

Table 1. The visual memory and cognition assessment in the control and test groups using Barnes maze task

Values are presented as mean \pm sem. N=5.

* means values are statistically significant when compared to the control

"a" means values are statistically significant when compared to the natural banana group

"b" means values are statistically significant when compared to the calcium carbide + banana group "c" means values are statistically significant when compared to the calcium carbide + banana + vit. C group

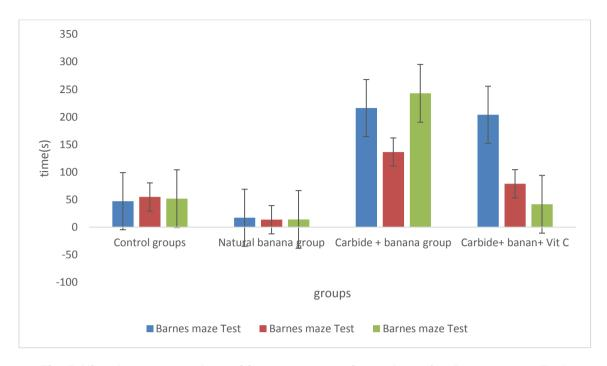

Fig. 5. Visual memory and cognition assessment in week 3 using Barnes maze Task

Week 2: The control group showed the normal cytoarchitecture of the reaions of the hippocampus. The CA1, 2, 3 and 4 regions are composed of pyramidal cells, while the dentate gyrus (DG) presented normal granular cells (Fig. 7, I& J). The group 2 (Natural Banana) showed increase in Neuronal density (Fig. 7, K& L). The group 3 (calcium carbide group), the hippocampus showed fewer cells in the molecular layer, decrease in neuronal density, more vacuolations of the pyramidal cells and disintegration of granule cells of the dentate gyrus were when compared with the control observed (Fig. 7, M & N). The group 4(Calcium carbide and Vitamin C showed more restored cytoarchitecture of the neurons with densely packed cells(Fig. 7, O& P).

Week 3: The control group showed the normal cytoarchitecture of the regions of the hippocampus. The CA1, 2, 3 and 4 regions showed well preserved pyramidal cells, while the granular cells of dentate gyrus (DG) were intact (Fig. 8, Q& R). The Group 2(Natural ripened Banana) showed more densely packed cells (Fig. 8, S&T).In Group 3, there was extensive vacuolation hippocampal cells of and disintegration of granule cells dentate gyrus, loosely packed cells, thus indicating neuronal cell death caused by CaC₂(Fig. 8, U& V). The group 4(Calcium carbide and Vitamin C. showed a restored cytoarchitecture of the neurons with densely packed cells(Fig. 8, W& X).

4. DISCUSSION

The toxicity of Calcium Carbide cannot be over emphasized, as several studies have revealed its toxicity on body organs including the liver, testis, kidney, spleen and blood parameters [11,12]. The use of calcium carbide as a ripening agent in developing, low- and middle-income countries is on the increase not minding its associated health hazards [13]. This unregulated and abuse of ripening agent may account for the rise in the cases of neurodegenerative diseases like dementia which was previously seen as a western disease. In Nigeria, it is seen as the cheapest and easiest way of ripening fruits for sales, in order to make large profits [14]. The key structure of memory formation passes through the hippocampus [15]. It is also involved in retention and retrieval of memories created [16]. This study shows that CaC₂causes depletion of the essential component of fruit and vegetables ripened with it.

4.1 Neurobehavioural Analysis

Barnes maze study demonstrated that the rats showed good visual memory and cognition in the group treated with naturally ripened banana compared to the other groups. This implies that naturally ripened banana increases the learning and memory capacities to form cognitive maps. This can be due to the presence of potassium in bananas that function in generating electrical charges that helps the cells to function properly. Also, banana contains tryptophan an essential amino acid important to produce serotonin which has a beneficial impact on learning and memory skills [17-21]. In the carbide treated banana group, it was observed that the rats were either reluctant or took longer time to perform a task as shown in the result. This is because calcium carbide has been proven to have very toxic effects such as mental confusion, mood disturbances, and sleepiness [22]. It can also cause alterations in haematological and biochemical parameters [23,24].

WEEK 1

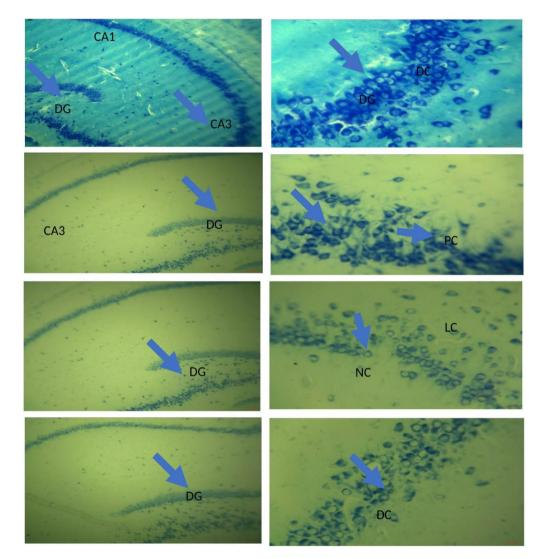

Fig. 6. Photomicrograph of Hippocampus at week 1; Group 1(control) A& B @ x100 & 400: The hippocampus for the control group showed normal cytoarchitecture (CA1) of the various regions. The pyramidal cells of the CA regions and the granular cells of the dente gyrus (DG)

are preserved.

- Group 2: (Natural ripened Banana) C & D @ x100 & 400: cell Proliferation, densely packed cells (DC), well preserved, cytoarchitecture (CA3)
- Group 3 (CaC₂ ripened Banana) E & F @ x100 & 400: Showed destruction of the pyramidal cell layer of the CA1 region, Necrotic Cell (NC), loosely arranged cells (LC)
- Group 4(CaC₂ ripened Banana + Vitamin C) W & X @ x100 & 400: Restored cytoarchitecture of the neurons with densely packed cells

Group 4(CaC₂ ripened Banana + Vitamin C) G & H @ x100 & 400:

WEEK 2

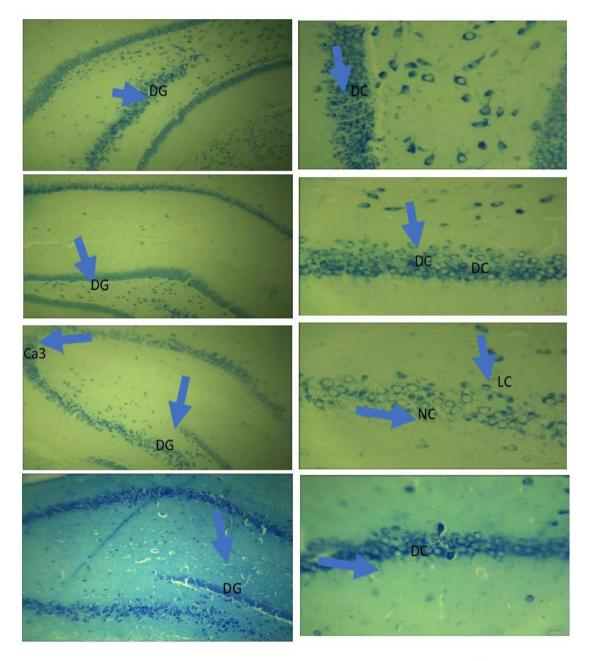

Fig. 7. Photomicrograph of Hippocampus at week 2. Group 1 (control) I & J @ x100 & 400: The hippocampus for the control group showed normal cytoarchitecture of the various regions. The pyramidal cells of the CA regions and the granular cells of the dente gyrus (DG) are preserved.

Group 2 (Natural ripened Banana) K & L @ x100 & 400: Densely packed cells (DC), well preserved cytoarchitecture

Group 3 (CaC2 ripened Banana) M & N @ x100 & 400: Showed destruction of the pyramidal cell layer of the CA3 region. Necrotic Cells (NC) and loosely arranged cells (LC)

Group 4 (CaC2 ripened Banana + Vitamin C) W & X @ x100 & 400: Restored cytoarchitecture of the neurons with evidence of cellular proliferation

Group 4(CaC2 ripened Banana + Vitamin C) O & P @ x100 & 400:

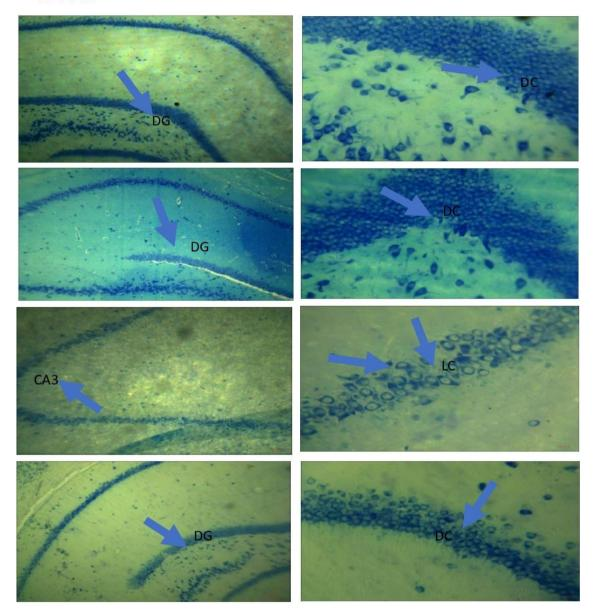

WEEK 3

Fig. 8. Photomicrograph of Hippocampus at week 3. Group 1(control) Q & R @ x100 & 400: The hippocampus for the control group showed normal cytoarchitecture of the various regions. The pyramidal cells of the CA regions and the granular cells of the dente gyrus (DG) are preserved.

Group 2(Natural ripened Banana) S & T @ x100 & 400: Densely packed cells, well preserved cytoarchitecture

Group 3 (CaC2 ripened Banana) U & V @ x100 & 400: Showed destruction of the pyramidal cell layer of the CA1 region. Necrotic Cells (NC) and Loosely Packed Cells (LC),
Group 4(CaC2 ripened Banana + Vitamin C) W & X @ x100 & 400:Restored cytoarchitecture of the neurons with densely packed cells, Proliferated Cells

The control group showed a general cytoarchitecture of the hippocampus with cellular integrity appearing normal, showing densely packed rounded neurons containing large vesicular nuclei, hence healthy. The natural

banana group showed a normal pyramidal layer formed of densely packed round neurons. The calcium carbide banana group, cells were seen to be loosely packed, distortions were observed, degenerative changes in axons of nuclei and neuronal vacuolation. Histological findings in this Calcium carbide group showed higher destruction of cells in the CA1, DG and CA3 regions of the pyramidal cell layer, molecular layer and granular cell layer in the CaC₂-induced groups. We observed more conspicuous changes in CA1 and CA3 regions than CA2 and CA4. The death of hippocampal cells caused by necrosis, and the loss of pain sensation which have been reported in our previous passive avoidance study may be due to phosphine present in CaC₂ which hindered the creation, retention and retrieval of memory observed in the subsequent trials. Phosphine a compound found in Calcium carbide causes agitation followed by convulsions, hyperactivity and lethargy in humans [25] and what has been referred to as necrosis or anesthesia in animals [26].

Histological results of this study clearly support earlier reports that phosphine contained in CaC₂ extensively destroys hippocampal neurons [27] and that phosphine induces excitotoxicity in the brain as revealed by Al-Azzawi et al. [28] and Potter et al. [29]. Based on the works by Alkayed et al. [30] and Zonta et al. [31], the above result could be said to be due to the disruption of astrocyte specific Na⁺, K - ATPase or its provocation of electrical changes in the hippocampus and cerebral cortex which is like those noticed during generalized seizure CaC₂ at lona duration increases acetvlcholine neurotransmission by suppressing acetylcholine esterase. Because acetylcholine is an excitatory neurotransmitter and the role of the esterase is to attenuate acetylcholine signaling, exposure to phosphine contained in CaC₂ would be expected to inhibit the attenuation. The net result would be overactive acetylcholine signaling, which would most likely be expressed as hyperactivity and in extreme cases, excitotoxicity [32] in the limbic regions extensive producing neuronal degeneration in the hippocampus, leading to learning and memory loss [27]. It has been reported that CaC₂ induces neurotoxicity by generating reactive oxygen species and these free radicals cause oxidative stress that result in brain neuronal damage [33,34]. Our previous study on the effect of calcium carbide on the hippocampus also reported neurodegeneration of CaC₂on the hippocampus and concurrent neurobehavioral changes in hippocampal-related learning and memory ability [35].

Neuronal distortion can cause information which are carried by the CA1 region from the CA3 region to the subiculum and out of the hippocampus to the entorhinal cortex to be affected and there won't be proper flow of information in the brain. This will lead to anterograde amnesia which implies that the rats might not be able to form new memories. This agrees with the work done by Di Gennero et al. [36] and Catherine [37] which showed that damage to the hippocampus will result in both anterograde and retrograde amnesia. The CA1 region is also involved in spatial movement. This implies that rats here might not be able to remember and form memories of a new environment they find themselves. Previous studies in arsenite-treated cultured primary rat hippocampal neurons showed symptoms of apoptosis such as decreased viable cell growth, cvtoplasm vacuoles, and nuclear condensation with intact membrane [38]. Similar changes were observed in the present study. Arsenate compound found in CaC₂ has also been reported to cause cell death in the brain and other body organs by Barret et al. [39] and Andrew et al. [40]. In the present study the group that received natural Banana showed proliferation of the neuronal cells, which means that the CaC₂. toxicity causes arrest in cellular growth. The reason for the mitotic figure seen could be because of tryptophan present in Banana. This is however in accordance with Brunner [41] who reported that limitation of tryptophan in the growth medium of mouse LM cells produces a growth arrest, presumably in G1, which is reversible, and which is attended by partially synchronous growth upon restoration of tryptophan. The mechanism by which tryptophan exerts its effects upon cellular proliferation and DNA synthesis in the absence of diminished protein synthesis is not clear [42].

Administration of vitamin C was seen to reduce the impairment caused by the CaC_2 . Vitamin C is an antioxidant which implies that it helps mop off free radicals produced by toxins hence the hippocampus appearing to be undergoing healing or regeneration. From this study, the ameliorative effect of the vitamin C was seen to be time dependent. In other words, rats in week three showed better and a more improved structure of the hippocampus than rats in week 1 which were given same doses of vitamin C.

5. CONCLUSION

In conclusion, this study has shown the neurodegenerative effects of CaC_2 on the hippocampus and demonstrates that such degenerative effects could lead to

neurobehavioral changes such as learning, and memory abilities as observed during the passive avoidance test. The mitotic figure observed in the Banana group proved that CaC_2 causes depletion of the essential nutrients of fruit ripened with it. However, this study also revealed the efficacy of Vitamin C in ameliorating the CaC_2 toxicity.

CONSENT

It is not applicable.

ETHICAL APPROVAL

Animal Ethic committee approval has been taken to carry out this study.

COMPETING INTERESTS

Authors have declared that no competing interests exist.

REFERENCES

- 1. Wasim MD, Dhua RS. Eating artificially ripened fruits is harmful. Current Science, 2010;99(12):25.
- 2. Ajayi AR, Mbah GO. Identification of indigenous ripening technologies of banana and plantain fruits among womenmarketers in Southeastern Nigeria. Journal of Agriculture Food Environment and Extension. 2007;6(2):60-66.
- 3. Hossain MF, Akhtar S, Anwar M. Health hazards posed by the consumption of artificially ripened fruits in Bangladesh. International Food Research Journal. 2015;22(5):1755-1760.
- 4. Fattah SA, Ali MY. Carbide ripened fruits A recent health hazard. Faridpur Medical College Journal. 2010;5(2):37.
- 5. Kjuus H, Andersen A, Langard S. Incidence of cancer among workers producing calcium carbide. Porsgrunn and the Cancer Registry of Norway, Norway; 2007.
- Kurtoglu SF, Yagmur H, Gümüs H, Kumandas S, Poyrazoglu M. Calcium carbide poisoning via food in childhood. Journal of Emergency Medicine. 2007; 32(2):179–180.
- 7. Shashi A, Jatinder K. Neuropathological changes in hippocampus in albino rat in fluoride toxicity. International Journal of

Basic and Applied Medical Sciences. 2016; 6(3):17-25.

- Bhatnagar M, Rao P, Sushma J, Bhatnagar R. Neurotoxicity of fluoride: neurodegeneration in hippocampus of female mice. Indian Journal of Experimental Biology. 2002;40(5):546-554.
- 9. NIH. Guidelines for the care and use of laboratory animals. NIH Guide. 1985;14(8). Available:https://grants.nih.gov/grants/guid e/historical/1985_06_25_Vol_14_No_08.p df.
- Thermofisher Scientific. Toxicology Information on Safety data sheet, 23rd January 2018; 2018. Available:https://www.thermofisher.in/store /msds?partNumber=X/0255/17&countryCo de=IN&language=en&brand=Fisher%20Ch emical
- Gbakon SA, Ubwa TS, Ahile UJ, Obochi O, Nnannadi I, Yusufu A, Ikagu M. Studies on changes in some haematological and plasma biochemical parameters in wistar rats fed on diets containing calcium carbide ripened mango fruits. International Journal of Food Science and Nutrition Engineering. 2018;8(2):27-36.
- Patoare Y, Hossain M, Islam MN, Chowdhury A, Seheli P, Hossain M, Hasnat A. Effect of calcium carbide on rat tissue. Dhaka University Journal of Pharmaceutical Sciences. 2007;6:93-98.
- 13. Dhembare AJ, Gholap AB, Kharde V. Effect of calcium carbide on dna, rna and protein contents in certain tissue of european rabbit, *Oryctolagus cuniculus* (linn.). Journal of. Experimental. Zoology. India. 2011;14(1):187-189.
- 14. Mariappan JJ. College of Arts and Science, Pudukkottai, Tamil Nadu; 2002.
- Graves M, Pickening A. Hippocampal involvement in spatial and working memory: A structural MRI analysis of patients with unilateral mesial temporal lobe sclerosis. Brain Cogn. 1999;41:39-65.
- 16. Fortin NJ, Wright SP, Elchenbaum H. Recollection like memory retrieval in rats is dependent on the hippocampus. Nature. 2004;431:188-191.
- 17. Cording J. Best winter foods for kids; 2015. Available:https://www.eatright.org/food/pla nning-and-prep/cooking-tips-andtrends/best-winter-foods-for-kids.
- 18. Harbottle L. Depression and diet [Fact sheet]; 2016.

Available:https://www.bda.uk.com/foodfact s DietDepression.pdf

- 19. Jenkins TA, Nguyen JCD, Polglaze KE, Bertrand PP. Influence of tryptophan and serotonin on mood and cognition with a possible role of the gut-brain axis. Nutrients. 2016;8(1):56.
- 20. Lindseth G, Helland B, Caspers J. The effects of dietary tryptophan on affective disorders. Archives of Psychiatric Nursing. 2015;29(2):102–107.
- 21. Sansone RA, Sansone LA. Sunshine, serotonin, and skin: A partial explanation for seasonal patterns in psychopathology? Innovations in Clinical Neuroscience. 2013;10(7–8):20–24.
- 22. Per H, Kurtoglu Yagmur F, Gumus H, Kumanda S, Poyrazoglu MH. Calcium carbide poisoning via food in childhood. J. Med. 2007;32:17980.
- 23. Okeke ES, Okagu IU, Okoye CO, Ezeorba TP. The use of calcium carbide in food and fruit ripening: Potential mechanisms of toxicity to humans and future prospects. Toxicology. 2022; 153112.
- Igbinaduwa PO, Aikpitanyi Iduitua RO. Calcium carbide –induced alteration of some hematology and serum biochemical parameters of wister Rat. Asian JA Pharmacology and Health Science. 2016; 6:1396–14006:
- Hüseyin P, Selim K, Fatih Yag M, Hakan G, Sefer K, Hakan MP. Calcium carbide poisoning via food in childhood. The Journal of Emergency Medicine. 2007; 32(2):179 –180,
- 26. Li JH, Rossman TC. Inhibition of DNA ligase activity by arsenite: A possible mechanism of its comutagenesis. Mol Toxicol. 1989;2:1–9.
- Nwoha PU, Ojo GB, Ajayi SA, Ofusori DA, Oluwayinka OP, Odukoya SA, Falana BA Garcinia kola diet provides slight neuroprotection to mice hippocampal neurons against neurotoxin. Journal of Environmental Neuroscience Biomedical. 2007; 1(2):125-136.
- Al-Azzawi M, Al-Hakkak Z, Al-Adhami B. *In vitro* inhibitory effects of phosphine on human and mouse serum cholinesterase. Toxicological & Environmental Chemistry. 1990;29:53–56.
- 29. Potter WT, Garry VF, Kelly JT, Tarone R, Griffith J, Nelson RL. Radiometric assay of red cell and plasma cholinesterase in pesticide appliers from Minnesota. Journal

of Toxicology and Applied Pharmacology. 1993;119:150–155.

- Alkayed NJ, Narayanan J, Gebreedhin D, Medhora M, Roman RJ, Harder DR. Molecular characterization of an arachidonic acid epoxygenase in rat brain astrocytes. Stroke. 1996;27(5):971-979.
- 31. Zonta M, Angulo MC, Gobbo S, Rosengarten B, Hossmann KA, Pozzan T, Carmignoto G. Neuron-to-astrocyte signaling is central to the dynamic control of brain microcirculation. Journal of Natural Neuroscience. 2003;6(1):5-6.
- 32. Valee BL, Ulmer DD, Wacker WEC. Arsenic toxicity and biochemistry. Arch. Ind. Heath. 1960;21:132-151.
- Anderson D, Yu TW, Phillips BJ, Schemezer P. The effect of various antioxidants and other modifying agents on oxygen-radical-generated DNA damage in human lymphocytes in the Comet assay. Mutation Res. 1994;307:261– 271.
- Prasanna V, Prabha TN, Tharanathan RN. Fruit ripening phenomena–An overview. Critical Reviews in Food Science and Nutrition. 2007;47(1):1-19.
- 35. Ibeachu PC, David LK, Mark TL. Neurodegenerative effects of calcium carbide on the hippocampus of Wistar Rats, IBRO Reports. 2019;7:33.
- Di Gennero G, Gammaldo LG, Quarato PP, Esposito V, Mascia A, Sparano A, Meldobes GN, Picardi A. Severe amnesia following bilateral medical temporal lobe damage occurring on two distinct occasions. Neurological Sciences. 2006; 27(2):129-133.
- 37. Catherine EM. Memory lost and the brain; 2006.

Available:www.memorylossonline.comglos sory?hippocampus.html

- 38. Yang D, Liang C, Jin Y, Wang D. Effect of arsenic toxicity on morphology and viability of enzyme in primary culture of rat hippocampal neurons. Journal of Hygiene Research. 2003;32:309-312.
- 39. Barrett JC, Lamb PW, Wang TC, Lee TC. Mechanisms of arsenic induced cell transformation. Biol. Trace Elem. Res. 1989; 21:421-429.
- 40. Andrew GS, Simon UT, John AU, Godwin OO, Alexander NI, Ikagu YM. Studies on changes in some haematological and plasma biochemical parameters in wistar rats fed on diets containing calcium carbide ripened mango fruits. International

Journal of Food Science and Nutrition Engineering. 2018;8(2):27-36.

- 41. Brunner. M. Regulation of DNA synthesis by amino acid limitation. Cancer Res. 1973;33:29 32.
- 42. Paul V. Woolley, III, Robert L. Dion, Vincent H. Bono, Jr. Effects of tryptophan deprivation on L1210 cells in culture. Cancer Research. 1974;34:1010-1014.

© 2022 Ibeachu and Nwidobie; This is an Open Access article distributed under the terms of the Creative Commons Attribution License (http://creativecommons.org/licenses/by/4.0), which permits unrestricted use, distribution, and reproduction in any medium, provided the original work is properly cited.

> Peer-review history: The peer review history for this paper can be accessed here: https://www.sdiarticle5.com/review-history/85535